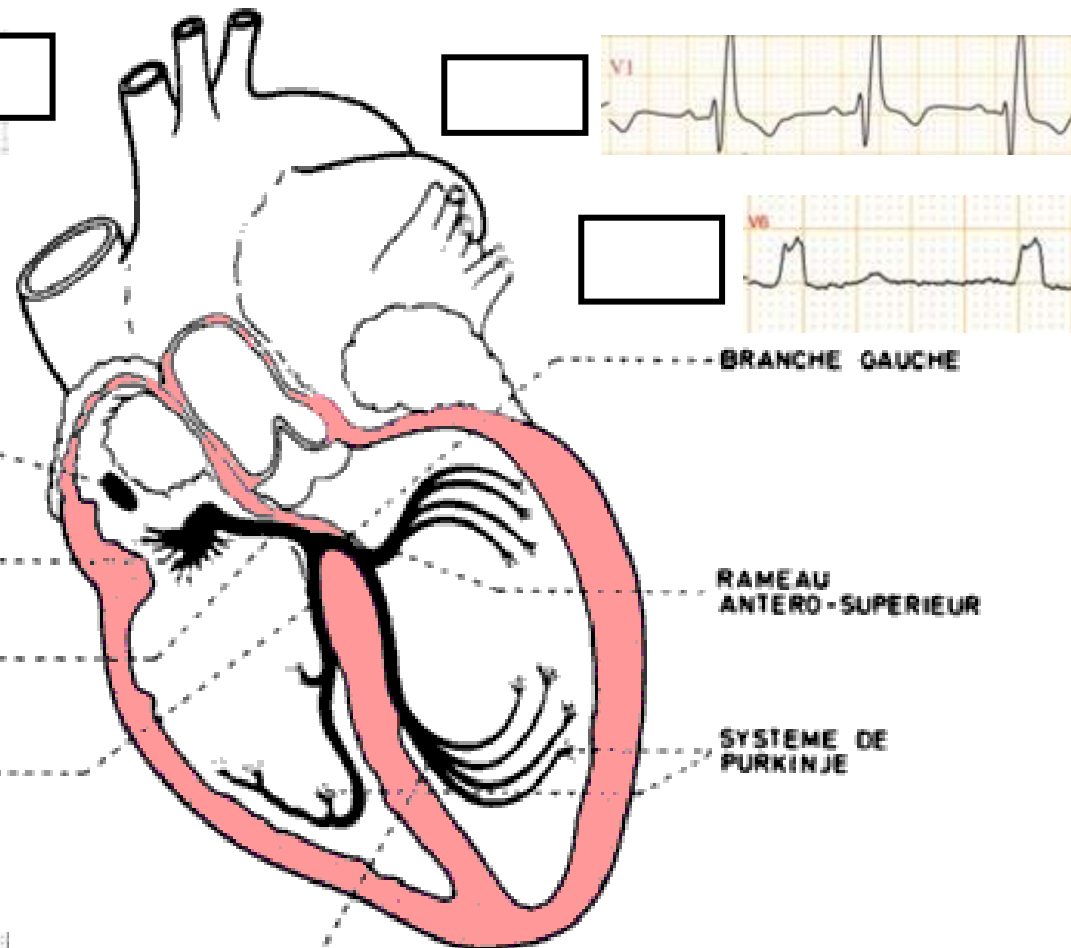
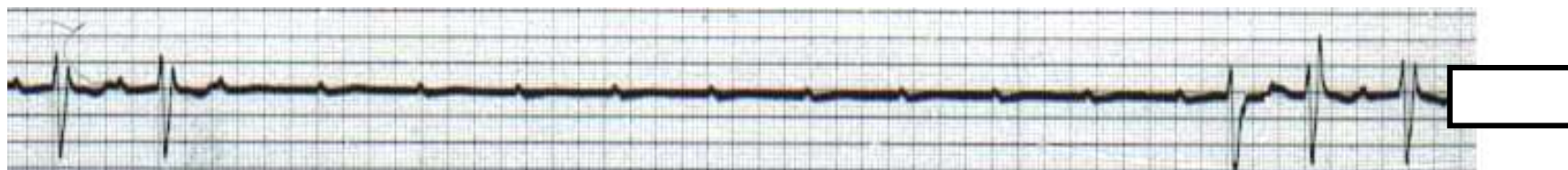
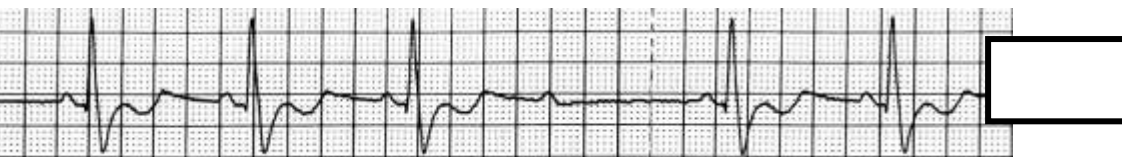
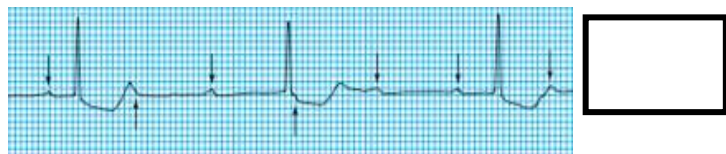
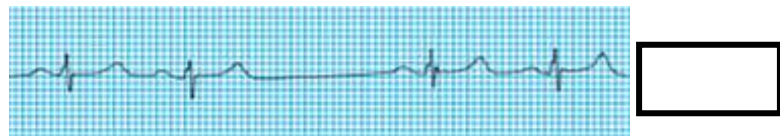


NOEUD SINUSAL

NOEUD AURICULO-
VENTRICULAIRE

TRONC COMMUN DU
FAISCEAU DE "HIS"

BRANCHE DROITE

RAMEAU POSTERO-INFERIEUR

BRANCHE GAUCHE

RAMEAU
ANTERO-SUPERIEUR

SYSTEME DE
PURKINJE

